# Ophthalmic manifestations of novel coronaviruses: precautionary measures and diagnostic possibilities

Suzana Konjevoda<sup>1</sup>, Samir Canovic<sup>1</sup>, Zrinjka Pastar<sup>2</sup>, Irena Tabain<sup>3</sup>, Vladimir Savic<sup>4</sup>, Ljubo Barbic<sup>5</sup>, Boris Dzelalija<sup>1</sup>, Katarina Vukojevic<sup>6</sup>, Vladimir Stevanovic<sup>5</sup>, Snjezana Mardesic<sup>6</sup>, Ivona Kosovic<sup>6</sup>, Tatjana Vilibic-Cavlek<sup>3,7</sup>

- <sup>3</sup> Croatian Institute of Public Health, Zagreb, Croatia
- <sup>4</sup> Croatian Veterinary Institute, Zagreb, Croatia
- <sup>5</sup> Faculty of Veterinary Medicine University of Zagreb, Zagreb, Croatia
- <sup>6</sup> University of Split School of Medicine, Split, Croatia
- 7 School of Medicine, University of Zagreb, Zagreb, Croatia

oronaviruses (CoVs) are diverse group of viruses that mainly affect birds and mammals. In contrast to common CoVs, novel CoVs, such as severe acute respiratory syndrome coronavirus (SARS-CoV), Middle East respiratory syndrome coronavirus (MERS-CoV) and SARS-CoV-2 are highly pathogenic, especially in the elderly and immunocompromised patients [1]. CoV are transmitted mainly through respiratory droplets and contact with infected persons, however the other routes of transmission including feco-oral as well as via contaminated hands or surfaces remain to be further studied [2].

Since reports suggest that number of patients presented with extra-pulmonary manifestations, including conjunctivitis, it is possible that SARS-CoV-2 could be transmitted by aerosol contact with conjunctiva as has been shown for SARS-CoV [3-6]. Recent reports indicated that many ophthalmologists involved in the diagnosis and treatment of the COVID-19 accidentally acquired SARS-CoV-2 infection, even from asymptomatic patients [7]. For example, according to data of the American Academy of Ophthalmology, an ophthalmologist working in Wuhan contracted the virus from an asymptomatic glaucoma patient in January 2020. Ophthalmologists may be particularly susceptible to infection due to the proximity between the patient and ophthalmologist during the ophthalmoscopy slit-lamp microscope examination which may be a source of spread among health care workers [8].

Rapid collection and testing of appropriate specimens from suspected COVID-19 patients is a priority for clinical management and outbreak control [9]. Real-time reverse-transcriptase polymerase chain reaction (RT-PCR) is recommended for diagnosis of SARS-CoV-2 infection. The viral loads in throat swab and sputum samples peaked at around 5-6 days after disease onset, ranging from 10<sup>4</sup> to 10<sup>7</sup> copies/mL during

Aerosol contact with conjunctiva is a possible route of SARS-CoV-2 transmission. this time. Sputum samples generally showed higher viral loads than throat swab samples [9,10].

Several recently published studies analyzed the presence of COVs in ocular samples (**Table 1**). In a study conducted in 2003 (Hong Kong) among 20 patients with SARS-CoV, tear swabs and conjunctival scrapings were taken randomly from one eye of all recruited patients and analyzed by culture and RT-PCR. SARS-CoV was not isolated in viral culture or detected by RT-PCR neither in tear nor in conjunctival scraping

•

<sup>&</sup>lt;sup>1</sup> General Hospital Zadar, Zadar, Croatia

<sup>&</sup>lt;sup>2</sup> University of Zadar, Zadar, Croatia

#### Table 1. Detection of novel coronaviruses in ocular samples

Virus	CLINICAL SAMPLES	Метнор	Tested patients	<b>P</b> OSITIVE PATIENTS	Reference
SARS-CoV	Tear swabs; conjunctival scrappings	RT-PCR; virus isolation	20	0	[11]
SARS-CoV	Tears	RT-PCR	36	3	[12]
SARS-CoV-2	Ocular discharges	RT-PCR	72	1	[4]
SARS-CoV-2	Tears; conjunctival secretions	RT-PCR	30	1	[3]
SARS-CoV-2	Conjunctival swabs	RT-PCR	67	1/2*	[5]
	SARS-CoV SARS-CoV SARS-CoV-2 SARS-CoV-2	SARS-CoVTear swabs; conjunctival scrappingsSARS-CoVTearsSARS-CoV-2Ocular dischargesSARS-CoV-2Tears; conjunctival secretions	SARS-CoVTear swabs; conjunctival scrappingsRT-PCR; virus isolationSARS-CoVTearsRT-PCRSARS-CoV-2Ocular dischargesRT-PCRSARS-CoV-2Tears; conjunctival secretionsRT-PCR	SARS-CoVTear swabs; conjunctival scrappingsRT-PCR; virus isolation20SARS-CoVTearsRT-PCR36SARS-CoV-2Ocular dischargesRT-PCR72SARS-CoV-2Tears; conjunctival secretionsRT-PCR30	SARS-CoVTear swabs; conjunctival scrappingsRT-PCR; virus isolation200SARS-CoVTearsRT-PCR363SARS-CoV-2Ocular dischargesRT-PCR721SARS-CoV-2Tears; conjunctival secretionsRT-PCR301

RT-PCR - real-time reverse-transcriptase polymerase chain reaction

\*Probable positive.

samples. Although the presence of virus cannot be excluded with certainty due to possible false-negative results, it seemed that conjunctival swabs or conjunctival scrapings are not useful samples for confirming or excluding the SARS-CoV diagnosis [11]. However, in another case series from Singapore, SARS-CoV was detected in tears of 3/36 tested patients sampled in the early phase (within 9 days of onset) of disease. This was the first case series reported with the detection of the SARS-CoV from tears and has important implications for the ophthalmology practice [12].

Three recent studies from China (one published and two non peer-reviewed preprints) assessed the tears and conjunctival secretions in SARS-CoV-2-infected patients. In a study conducted in Hangzhou on 30 patients, samples of tear and conjunctival secretions obtained from the only one patient with conjunctivitis yielded positive RT-PCR results [3]. One study from Wuhan identified conjunctivitis in two (2.78%) of 72 patients with confirmed COVID-19 infection. SARS-CoV-2 RNA was found in ocular discharges by RT-PCR in one patient. Although SARS-CoV-2 was rarely detected in ocular samples, the possibility of eye infection and the ocular route as a potential infection source should be considered and further examined [4].

Another study from Wuhan enrolled 67 cases with confirmed or probable COVID-19 infection. Conjunctival swab samples from one patient showed positive RT-PCR result, while two patients yielded probable positive RT-PCR result. None of the patients showed ocular symptoms. The only one patient with conjunctivitis as the first symptom had negative conjunctival sac test for SARS-CoV-2. Although the authors suspected the incidence of SARS-CoV-2 infection through conjunctiva is extremely low, the nosocomial infection after occupational exposure is a possible route [5]. However, all these results are based on a small number of patients, therefore further studies are needed to confirm this observation

Detection of SARS-CoV-2 in ocular discharges highlights the need for appropriate precaution to prevent transmission through ocular secretions.

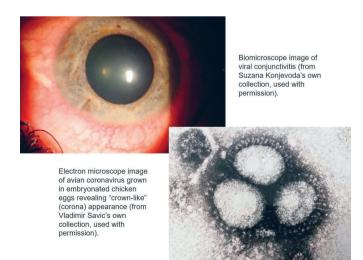

Photo: From co-author's own collections (used with permission).

and evaluate the impact of SARS-CoV-2 on eyes [3-5].

In contrast to human CoVs, nonhuman CoVs frequently cause ocular disease in different animal species following intraocular inoculation which indicate that ocular exposure may represent a meaningful route of entry for these viruses and should not be ignored [1,13].

Recent data showed that novel CoVs can remain infectious on inanimate surfaces (metal, glass, plastic) at room temperature for up to 9 days, while higher temperatures (>30°C) reduced the duration of virus persistence [14]. In addition, one study evaluated the stability of SARS-CoV-1 and SARS-CoV-2 in aerosols. SARS-CoV-2 remained viable in aerosols throughout the duration of experiment (3 hours), with a reduction in infectious titer from  $10^{3.5}$  to  $10^{2.7}$  TCID<sub>50</sub> per liter of air [15]. CoVs can be efficiently inactivated by surface disinfection procedures with 62%-71% ethanol, 0.5% hydrogen peroxide or 0.1% sodium hypochlorite within 1-minute exposure. Other biocidal agents such as 0.05%-0.2% benzalkonium chloride or 0.02% chlorhexidine digluconate are less effective. A similar effect can be expected against the SARS-CoV-2 [11].

## CONCLUSION

Studies so far have shown multiple routes of CoVs transmission including conjunctiva. The presence of CoVs in tears and conjunctival discharges may affect precaution practices and sites of sampling for CoVs diagnosis. These secretions may be potentially hazardous, however, there are still no data about the infectivity (viral load) and clinical significance of these specimens. Although contamination from the upper respiratory tract cannot be ruled out, the ability to detect and isolate the SARS-CoV-2 in tears in some patients should be considered as an additional diagnostic tool since tear sampling is both simple and easily repeatable.

Although conjunctivitis is not common symptoms of SARS-CoV-2, we would like to point out that ophthalmologists should keep in mind that patients from areas with documented virus circulation may represent cases of COVID-19, therefore, it is very important to recognize possible early ocular manifestations [15]. The presence of SARS-CoV-2 in ocular discharges emphasizes the need for appropriate precaution to prevent transmission through ocular secretions [16]. Protection for the mouth, nose (N-95 mask) and eyes (goggles or shield) when managing patients potentially infected with SARS-CoV-2 should be recommended in order to reduce the risk of infection and increase the control of disease.

In addition, although the viral load of novel CoVs on inanimate surfaces is not known, it is expected that surface disinfection with commonly used disinfectants should be effective in reducing the virus transmission. Moreover, ophthalmic instruments, especially those in direct contact with patient's mucosal membranes should be immediately disinfected. Frequent hand washing is also very important.

## Funding: None.

Authorship contributions: All authors contributed to writing and conceptualizing the manuscript.

**Competing interests**: The authors completed the ICMJE Unified Competing Interest form (available upon request from the corresponding author), and declare no conflicts of interest.

- 1 Belser JA, Rota PA, Tumpey TM. Ocular tropism of respiratory viruses. Microbiol Mol Biol Rev. 2013;77:144-56. Medline:23471620 doi:10.1128/MMBR.00058-12
- 2 Luo C, Yao L, Zhang L, Yao M, Chen X, Wang Q, et al. Possible transmission of severe acute respiratory syndrome coronavirus 2 (SARS-CoV-2) in a public bath center in Huai'an, Jiangsu Province, China. JAMA Netw Open. 2020;3:e204583. Medline:32227177 doi:10.1001/jamanetworkopen.2020.4583
- 3 Xia J, Tong J, Liu M, Shen Y, Guo D. Evaluation of coronavirus in tears and conjunctival secretions of patients with SARS-CoV-2 infection. J Med Virol. 2020. Epub ahead of print. Medline:32100876 doi:10.1002/jmv.25725
- 4 Zhang X, Chen X, Chen L, Deng C, Zou X, Liu W, et al. The infection evidence of SARS-COV-2 in ocular surface: a singlecenter cross-sectional study. medRxiv; preprint doi: https://doi.org/10.1101/2020.02.26.20027938
- 5 Zhou Y, Zeng Y, Tong Y, Chen C. Ophthalmologic evidence against the interpersonal transmission of 2019 novel coronavirus through conjunctiva. medRxiv preprint doi: https://doi.org/10.1101/2020.02.11.20021956
- **6** Qing H, Li Z, Yang Z, Shi M, Huang Z, Song J, et al. The possibility of COVID-19 transmission from eye to nose. Acta Ophthalmol. 2020. Epub ahead of print. Medline:32189463 doi:10.1111/aos.14412
- 7 Lu CW, Liu XF, Jia ZF. 2019-nCoV transmission through the ocular surface must not be ignored. Lancet. 2020;395:e39. Medline:32035510 doi:10.1016/S0140-6736(20)30313-5
- 8 Seah I, Su X, Lingam G. Revisiting the dangers of the coronavirus in the ophthalmology practice. Eye (Lond). 2020. Epub ahead of print. Medline:32029919 doi:10.1038/s41433-020-0790-7
- 9 World Health Organization. Laboratory testing for coronavirus disease (COVID-19) in suspected human cases: interim guidance. Available: www.who.int/publications-detail/laboratory-testing-for-2019-novel-coronavirus-in-suspected-human-cases-20200117. Accessed: 2 April 2020.
- Pan Y, Zhang D, Yang P, Poon LLM, Wang Q. Viral load of SARS-CoV-2 in clinical samples. Lancet Infect Dis. 2020;20:411-2. Medline:32105638 doi:10.1016/S1473-3099(20)30113-4
- 11 Chan WM, Yuen KS, Fan DS, Lam DS, Chan PK, Sung JJ. Tears and conjunctival scrapings for coronavirus in patients with SARS. Br J Ophthalmol. 2004;88:968-9. Medline:15205249 doi:10.1136/bjo.2003.039461
- 12 Loon SC, Teoh SC, Oon LL, Se-Thoe SY, Ling AE, Leo YS, et al. The severe acute respiratory syndrome coronavirus in tears. Br J Ophthalmol. 2004;88:861-3. Medline:15205225 doi:10.1136/bjo.2003.035931
- 13 Seah I, Agrawal R. Can the coronavirus disease 2019 (COVID-19) affect the eyes? A review of coronaviruses and ocular implications in humans and animals. Ocul Immunol Inflamm. 2020;28. Epub ahead of print. Medline:32175797 doi:1 0.1080/09273948.2020.1738501

- 14 Kampf G, Todt D, Pfaender S, Steinmann E. Persistence of coronaviruses on inanimate surfaces and their inactivation with biocidal agents. J Hosp Infect. 2020;104:246-51. Medline:32035997 doi:10.1016/j.jhin.2020.01.022
- 15 van Doremalen N, Bushmaker T, Morris DH, Holbrook MG, Gamble A, Williamson BN, et al. Aerosol and surface stability of SARS-CoV-2 as compared with SARS-CoV-1. N Engl J Med. 2020. Epub ahead of print. Medline:32182409 doi:10.1056/ NEJMc2004973
- 16 Li JO, Lam DSC, Chen Y, Ting DSW. Novel coronavirus disease 2019 (COVID-19): The importance of recognising possible early ocular manifestation and using protective eyewear. Br J Ophthalmol. 2020;104:297-8. Medline:32086236 doi:10.1136/bjophthalmol-2020-315994

### Correspondence to: Katarina Vukojevic, MD PhD, Full Professor University of Split School of Medicine Šoltanska 2, 21000 Split Croatia kvukojev@gmail.com